ARTROSIS FEMORO- PATELAR AISLADA

Artrosis FP aislada

- Varon 38 años
- Dolor FP bilat intenso
- Cirugias previas:
 - OT derotatoria tibia bilat hace 12 años
 - Desbridamientos artroscopia, Pridie, AH, PRP
- 0/130°, normo eje, dolor predominio faceta ext, sin derrame

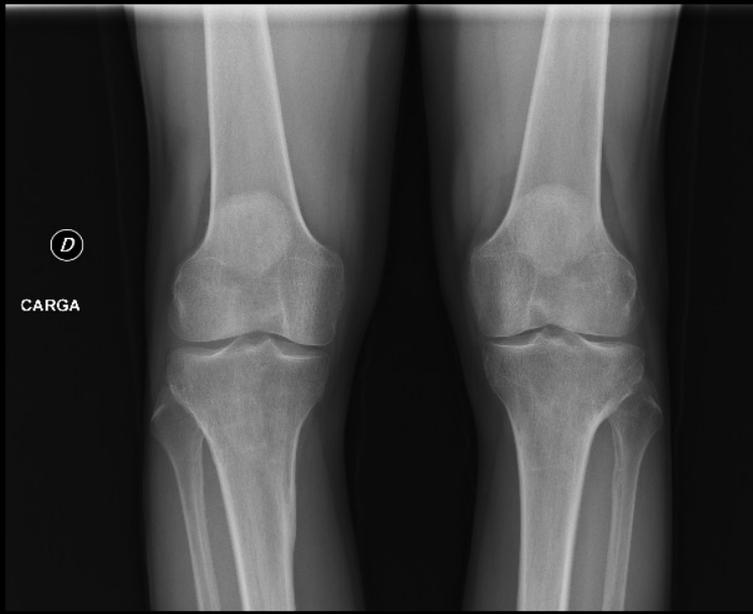

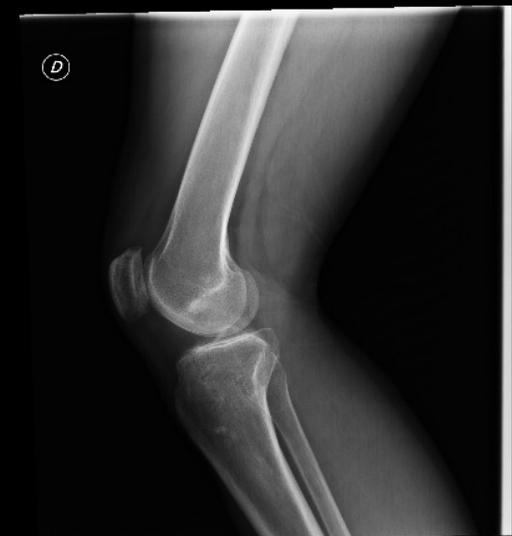

SD 28/2/2022



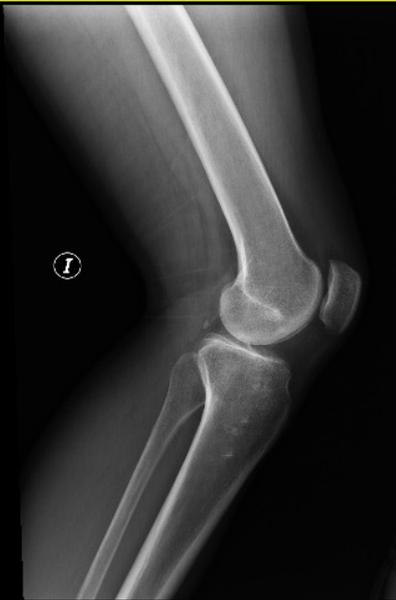

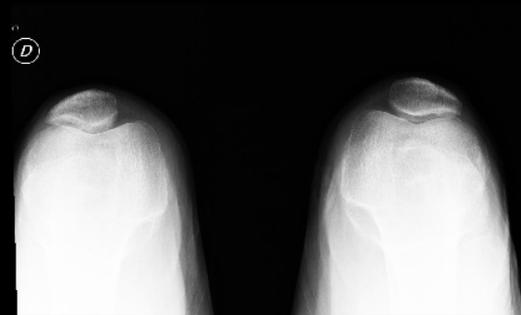

SD 28/2/2022





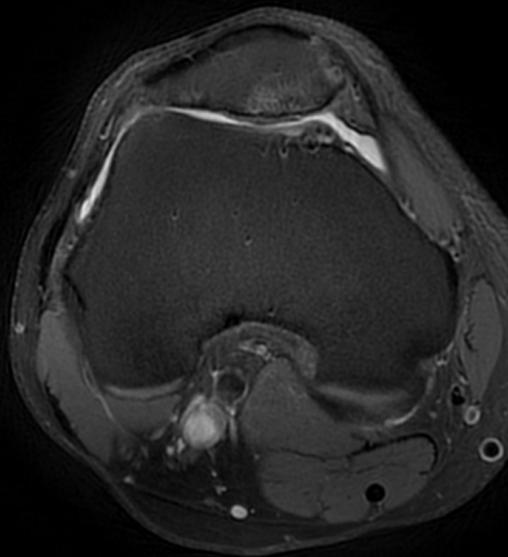

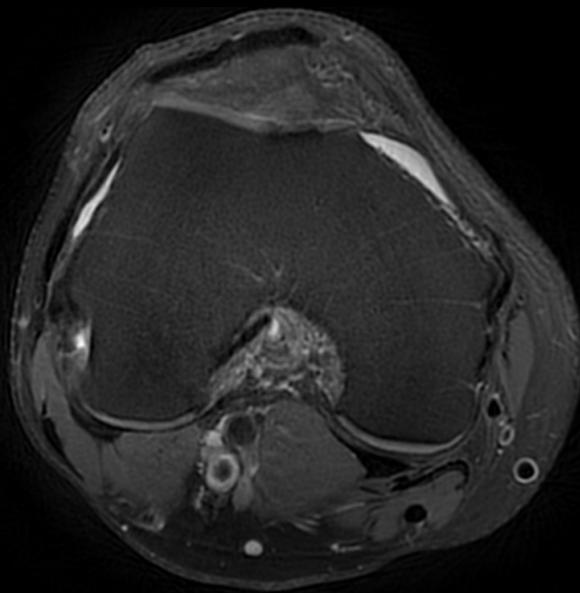

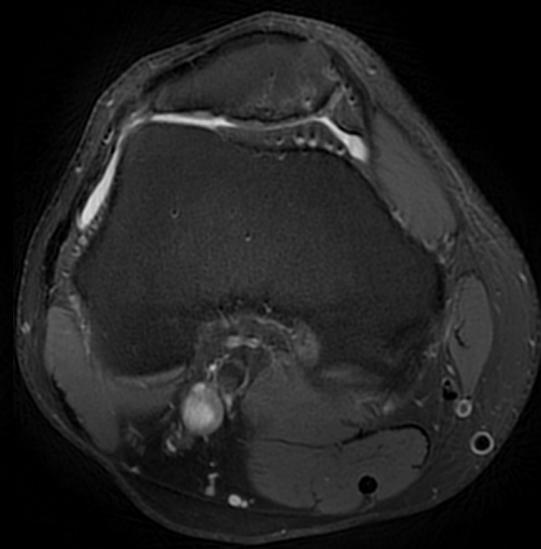

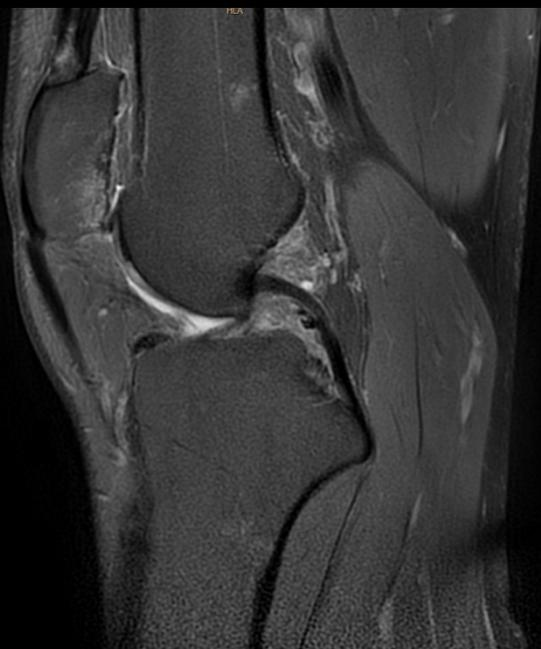

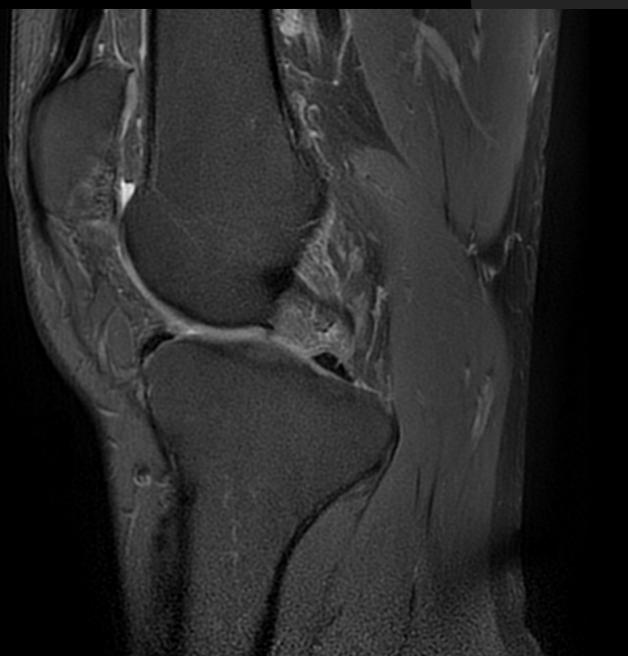

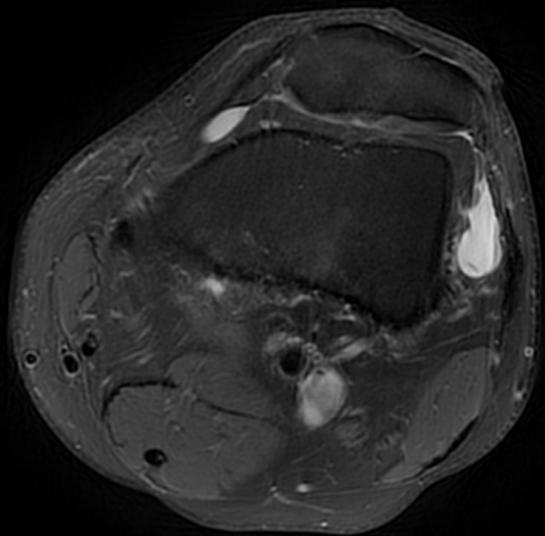

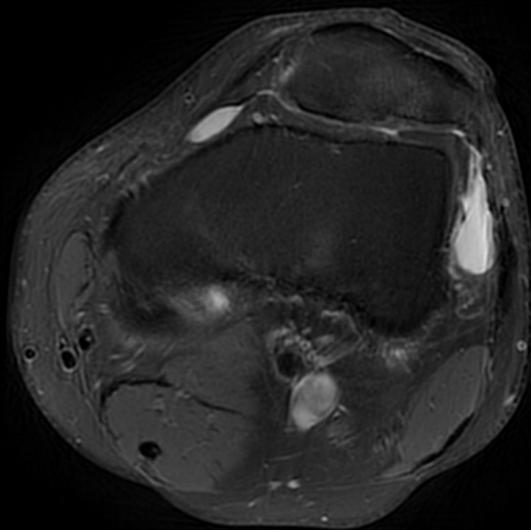

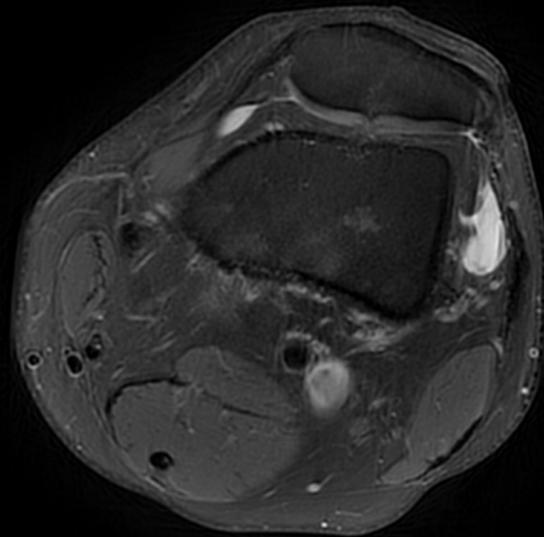

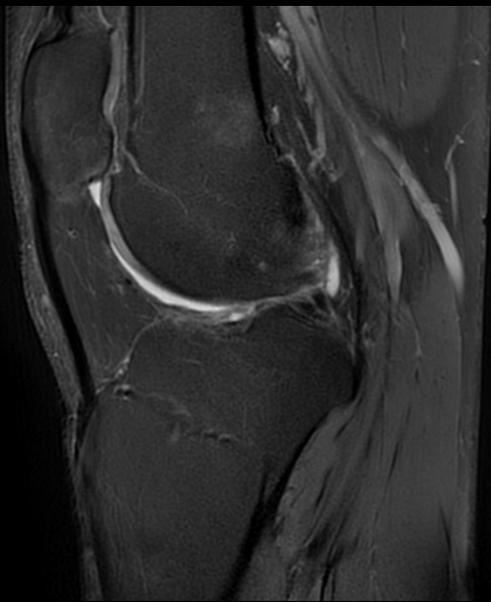

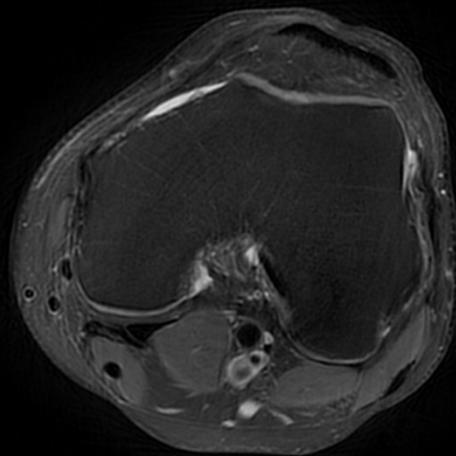

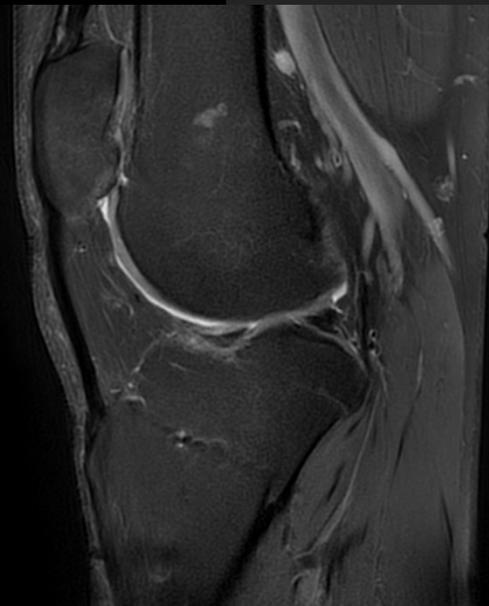

Artropatia FP avanzada

¿Y ahora que?